CASE REPORT

Open Access



Hemicerebellitis can drive handedness shift

Mario Mascalchi^{1*}, Matteo Lenge², Andrea Bianchi¹, Emanuele Bartolini², Gioele Gavazzi¹, Flavio Giordano³ and Renzo Guerrini²

Abstract

Background: Hemicerebellitisis a rare acquired condition, typical of the pediatric age. A residual switched handedness may develop after remission of acute cerebellar symptoms.

Case presentation: Herein we describe a motor functional MRI studyperformed in a 35-year old girl who had switched to left-handedness after acute right hemicerebellitis in childhood. During left hand tapping, we observed activation in the right primary sensori-motor cortex, right supplementary motor area and left superior cerebellum. During right hand tapping bilateral activations of primary sensori-motorcortex and superior cerebellum including the vermis and activation of the right supplementary motor area were observed. We speculate that during right hand tapping both the ipsilateral and contralateralpre-central gyri and the ipsilateral cerebellum would be engaged in order to recover the tapping internal model of action. From this perspective the ipsilateral pre-central gyrus might serve as are transmission station of information from the healthy cerebellum to the contralateral pre-central gyrus.

Conclusion: Selective damage of the right half of the cerebellum due to hemicerebellitis in childhood can drive shift of lateralized hand functions in the cerebrum.

Keywords: Cerebellum: Childhood, fMRI, Brain mapping

Background

Hemicerebellitis, namely acute inflammation of half of the cerebellum, is a rare acquired condition with obscure pathophysiology, typical of the pediatric age. It is associated with hemiatrophy of the cerebellum at follow-up [1]. At onset, most patients exhibit cerebellar symptoms, which gradually remit in 1-12 weeks. A residual switched handedness has been reported in preschool age children who suffered from right sided hemicerebellitis [1].

Hemicerebellitis may serve as a model for the possible influence of an intervening cerebellar damage in the developing brain, especially on lateralized brain functions as handedness. Functional MRI (fMRI) is a non-invasive tool to study handedness [2].

We describe herein a girl who following acute right hemicerebellitis, at 9 years of age, switched to lefthandedness after having previously developed as clearly right-handed. MRI at 35 years of age showed right hemiatrophy of the cerebellum and fMRI during execution of

¹Neuroimaging Unit, A. Meyer Children's Hospital, University of Florence, Viale Pieraccini 23, 50139 Florence, Italy a simple motor task were consistent with shifted hand-edness to the left side.

Clinical report

Case presentation

Family historywas negative for neurological disorders. The patient was born at term from dystocic delivery with respiratory distress (Apgar 3/8). The neonatal period was reported as normal and she acquired developmental milestones in due time. She was right-handed in childhood. At age 9 years she manifested an afebrile episode of acute unsteadiness, headache, vomiting, dysgraphia and right sided intention tremor. After unrevealing head CT scan and progressive neurological improvement over one week, she was discharged with a diagnosis of acute cerebellar syndrome. However, because of residual difficulty with use of her right hand she spontaneously began to use the left as the preferred hand for writing and other daily activities.

At 35 years of age, neurological examination showed intention tremor of the right hand. She could write with either hand, but writing or drawing with left hand was smooth and accurate, whereas if performed with the



© The Author(s). 2017 **Open Access** This article is distributed under the terms of the Creative Commons Attribution 4.0 International License (http://creativecommons.org/licenses/by/4.0/), which permits unrestricted use, distribution, and reproduction in any medium, provided you give appropriate credit to the original author(s) and the source, provide a link to the Creative Commons license, and indicate if changes were made. The Creative Commons Public Domain Dedication waiver (http://creativecommons.org/publicdomain/zero/1.0/) applies to the data made available in this article, unless otherwise stated.

^{*} Correspondence: m.mascalchi@dfc.unifi.it

Full list of author information is available at the end of the article

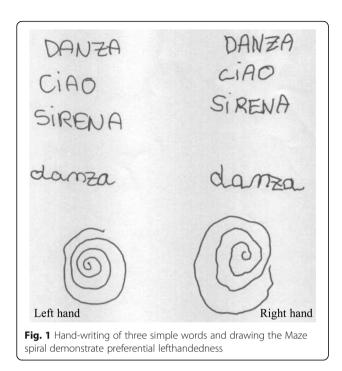

right hand they were decomposed due to intention tremor (Fig. 1).

Methods

Edinburgh inventory [3] confirmed left handedness (-50 score). MRI, performed at age 35 on a 3 T system (Achieva, Philips Healthcare, Netherlands equipped with a 32 channel phased-array head coil) showed a marked decrease of the volume of the right cerebellar hemisphere, with T2 high intensity signal of the right

cerebellar cortex (Fig. 2). For the fMRI experiment we used a T2*- weighted echo-planar imaging (EPI) sequence (TR/TE = 3000/35 ms, FA = 90° , slice thickness = 4 mm, FOV = 230 mm × 230 mm, number of slices = 24, matrix size = 96×94). One hundred scans were acquired, for a total acquisition time of 5.09 min, from which the first 3 scans were discarded to avoid T1-related relaxation effects. Two fMRI experiments were performed during hand tapping with either hand. A visual cue at 1 Hz using SensaVue fMRI equipment (Invivo Corporation, Gainesville, FL, USA) was delivered through a mirror attached to the head coil.

Results

The results of the fMRI experiments are shown in Fig. 2 and summarized in Table 1. During left hand tapping fMRI showed activation of the right primary sensorimotor cortex (SM1) and supplementary motor area (SMA) and of the left superior cerebellum. During right hand tapping there were bilateral activations of SM1 and of superior cerebellum including the vermis and activation of the right SMA.

Discussion

The more lateralized brain activation during left hand tapping in our patient is consistent with the handedness shift to the left side that was clinically observed. This finding substantially mirrors data from the fMRI study by Grabowska et al. [2] who examined right or left handers during motor tasks performed with the preferred and non preferred hand. In right handers, they observed a general predominance of left hemispheric activation with respect to activation of the contralateral hemisphere.

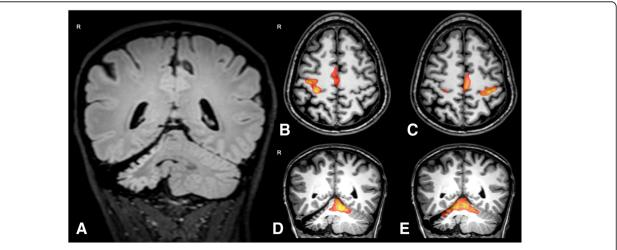

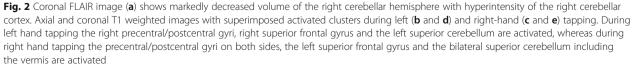

experiments	
ARI	
⇐	
÷	
þ	
ts	
SU	
Results	
-	
-	
å	
Ê	
•	

Brain region		Left hand tapping	g									Right h	Right hand tapping	ing								
	Right	Right hemisphere	ιD			Left he	-eft hemisphere					Left he	eft hemisphere				Right h€	Right hemisphere	0			
	Z-max	Z-max X (mm) Y (mm) Z (mm) N _{RH} Z-max X (mm) Y (mm) Z (mm) N _{LH} LI Z-max X (mm) Y (mm) Z (mm) N _{LH} Z-max X (mm) Y (mm) Z (mm) N _{LH} LI	Y (mm)	Z (mm)	N _{RH}	Z-max	X (mm)	Y (mm)	Z (mm)	NLH	∣⊐	Z-max	X (mm)	Y (mm)	Z (mm)	NLH	Z-max	(mm) X	Y (mm)	Z (mm)	N _{RH}	
Precentral/ postcentral	10.2	10.2 29.0 –27.8 60.3	-27.8	60.3	203 -	I	I	I	I	0	Ţ,	10.2	0 –1 10.2 –34.0 –29.6 68.2 241 6.76 26.3 –27.4 59.2 17 0.868	-29.6	68.2	241	6.76	26.3	-27.4	59.2	17	0.868
Superiorfrontal 8.52 6.88 –6.13 58.6	1 8.52	6.88	-6.13	58.6	64	I	I	I	I	0	Ī	8.97	0 –1 8.97 –1.74 –22.0 57.5	-22.0	57.5	213	I	I	I	I	0	-
Cerebellum	I	I	I	Ι	0	10.8	-11.4	-52.4	-15.7	1178	Ī	10.5	0 10.8 -11.4 -52.4 -15.7 1178 -1 10.5 -13.7 -47.9 -14.4 506 11.3 14.4 -84.9 -25.9 5092 0.819	-47.9	-14.4	506	11.3	14.4	-84.9	-25.9	5092	0.819
Functional cluster analysis of left and right hand fMRI tasks with correction of multiple comparison (z = 6, $P < 0.05$). Laterality index (L) is calculated as Ll = N _{LH} - N _{RH} / N _{LH} + N _{RH} , with N the number of voxels on left hemisphere (LH) and right hemisphere (RH) [9]. X, Y, Z are the MNI152 space coordinates of the peak	er analysi.) and righ	is of left and It hemisphe	d right han :re (RH) [9]	id fMRI tasl I. X, Y, Z are	ks with e the A	n correcti ANI152 s	ion of mult pace coorc	tiple comp Jinates of t	arison (z = he peak	: 6, P <	0.05).	Laterality	/ index (Ll)	is calculat	ed as Ll =	N _{LH} - N⊧	_{кн} / N _{LH} +	N _{RH} , with I	N the num	lber of vox	tels on I	eft

In left handers this pattern was reversed. Interestingly, individuals who, according to a now overcome educational consuetude, had been forced to switch their left-hand preference towards the right side at an early age, termed "converted left-handers", did not show such an asymmetry and shared features of both right-handers and lefthanders.

The activated areas in the anterior cerebellum (lobule V and VI) of our patient correspond to the brain regions activated during motor tasks in healthy subjects [4]. The activation during right hand tapping of the superior vermis adjacent to the right cerebellar hemisphere may be expression of plasticity phenomena which typically involve nervous tissue bordering the damaged one [5]. Whilst the left lateralization during left hand tapping is consistent with ipsilateral cerebellar somatotopy [4], the bilateral cerebellar activation during right hand tapping could be interpreted according to the theory of internal models of actions. According to this theory, the neural representations of the external world would be stored in the cerebellum [6, 7] with the function to predict and adjust movements [8]. Therefore, during right hand tapping, bilateral pre-central gyrus and cerebellum activations in our patient might be explained in terms of a compensation process due to the acquired damage of the right cerebellar hemisphere. We speculate that during right hand tapping both the ipsilateral and contralateral pre-central gyri and the ipsilateral cerebellum would be engaged in order to recover the tapping internal model of action. In particular, from this perspective, during right hand tapping, the ipsilateral pre-central gyrus might serve as a retransmission station of information from the healthy cerebellum to the contralateral precentral gyrus.

Conclusions

Our observation indicates that selective damage of the right half of the cerebellum due to hemicerebellitis in childhood and the corresponding compromise of lateralized cerebellar functions in the motor scheme or control can drive shift of lateralized hand functions in the cerebrum.

Abbreviations

CT: Computed Tomography; EPI: Echo Planar Imaging; FA: Flip Angle; fMRI: Functional MRI; FOV: Field of View; MRI: Magnetic Resonance Imaging; SM1: Primary Sensory Motor cortex; SMA: Supplementary Motor Area; TE: Echo Time; TR: Repetition Time

Acknowledgements

Not applicable.

Funding

No funding was obtained for this case report.

Availability of data and materials

Dott. Matteo Lenge at matteo.lenge@unifi.it can provide raw data for fMRI elaboration.

Authors' contributions

MM had the idea of the study, discussed the results and wrote the paper draft; ML performed the fMRI analyses and discussed the study results; AB performed the acquisition of the fMRI data, performed the literature review and critically discussed the results; EB performed the hospital record review, clinically evaluated the patient and discussed critically the results; GG discussed the results and provided data interpretation; FG discussed the results and critically reviewed the manuscript; RG critically reviewed the data and the paper. All Authors read and approved the final version of the manuscript.

Ethics approval and consent to participate

Not applicable.

Consent for publication

The participant provided a signed consent to publish and report individual patient data.

Competing interests

The authors declare that they have no competing interests.

Publisher's Note

Springer Nature remains neutral with regard to jurisdictional claims in published maps and institutional affiliations.

Author details

¹Neuroimaging Unit, A. Meyer Children's Hospital, University of Florence, Viale Pieraccini 23, 50139 Florence, Italy. ²Neurology Unit and Laboratories, A. Meyer Children's Hospital, University of Florence, Viale Pieraccini 23, 50139 Florence, Italy. ³Pediatric Neurosurgery Unit, A. MeyerChildren's Hospital, University of Florence, Viale Pieraccini 23, 50139 Florence, Italy.

Received: 24 July 2017 Accepted: 11 September 2017 Published online: 14 September 2017

References

- Carceller Lechón F, Duat Rodríguez A, Sirvent Cerdá SI, Khabra K, de Prada I, García-Peñas JJ, et al. Hemicerebellitis: report of three paediatric cases and review of the literature. Eur J Paediatr Neurol. 2014;18:273–81.
- Grabowska A, Gut M, Binder M, Forsberg L, Rymarczyk K, Urbanik A. Switching handedness: fMRI study of hand motor control in righthanders, left-handers and converted left-handers. Acta Neurobiol Exp (Wars). 2012;72:439–51.
- Oldfield RC. The assessment and analysis of handedness: the Edinburgh inventory. Neuropsychologia. 1971;9:97–113.
- Stoodley CJ, Schmahmann JD. Functional topography in the human cerebellum: a meta-analysis of neuroimaging studies. NeuroImage. 2009;44:489–501.
- Merzenich MM, Nelson RJ, Stryker M, Cynade MS, Schoppmann A, Zook JM. Somatosensory cortical map changes following digit amputation in adult monkeys. J Comp Neurol. 1984;224:591–605.
- Ito M. Control of mental activities by internal models in the cerebellum. Nat Rev Neurosci. 2008;9:304–13.
- Wolpert DM, Miall RC, Kawato M. Internal models in the cerebellum. Trends Cogn Sci. 1998;2:338–47.
- Kawato M. Internal models for motor control and trajectory planning. Curr Opin Neurobiol. 1999;9:718–27.
- Seghier ML. Laterality index in functional MRI: methodological issues. Magn Reson Imaging. 2008;26:594–601.